KODURI LAXMI

07/05/2022 10:07:08

68 Years

Female

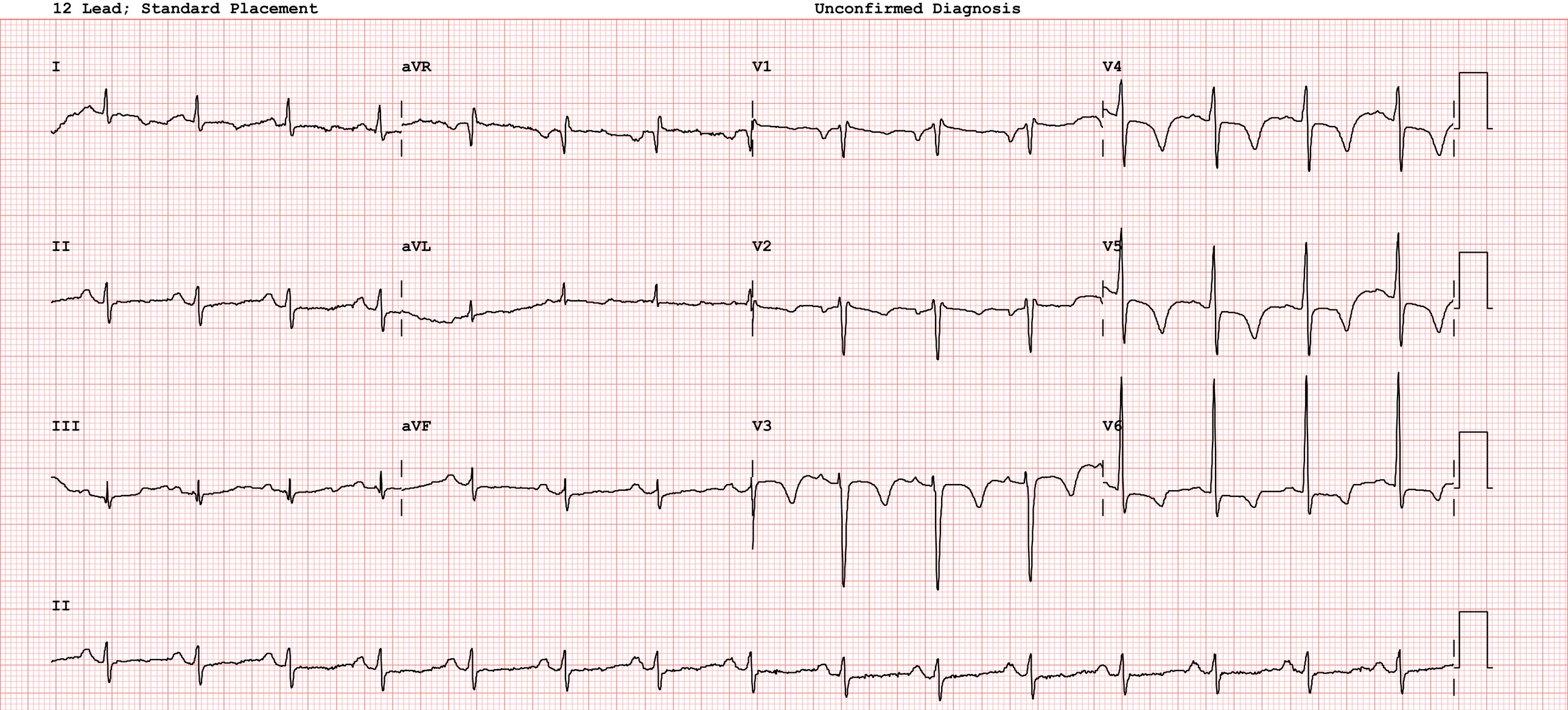
SRINIVASA HEART CENTRE,HNK,WGL.

Rate	91	. SINUS RHYTHM.....normal P axis, V-rate 50- 99
RR	659	. LEFT ATRIAL ENLARGEMENT.....P, P'>60mS, <-0.15mV V1
PR	157	. BORDERLINE LEFT AXIS DEVIATION.....QRS axis (-15,-29)
QRSD	97	. RSR' IN V1 OR V2, PROBABLY NORMAL VARIANT.....small R' only
QT	439	. ABNRM T, PROBABLE ISCHEMIA, ANTEROLATERAL LDS.....T <-0.50mV, I aVL V2-V6
QTcB	541	. PROLONGED QT INTERVAL.....QTc >500mS
QTcF	504	. BASELINE WANDER IN LEAD(S) I
--AXIS--		
P	50	
QRS	-27	
T	211	

- ABNORMAL ECG -

12 Lead; Standard Placement

Unconfirmed Diagnosis



Device:

Speed: 25 mm/sec

Limb: 10 mm/mV

Chest: 10.0 mm/mV

F 60~ 0.15-150 Hz

100B CL

P?